RADIOLOGIE
BERLIN
SCHÖNEBERG

PZ
CZ
TZ
US
AFS



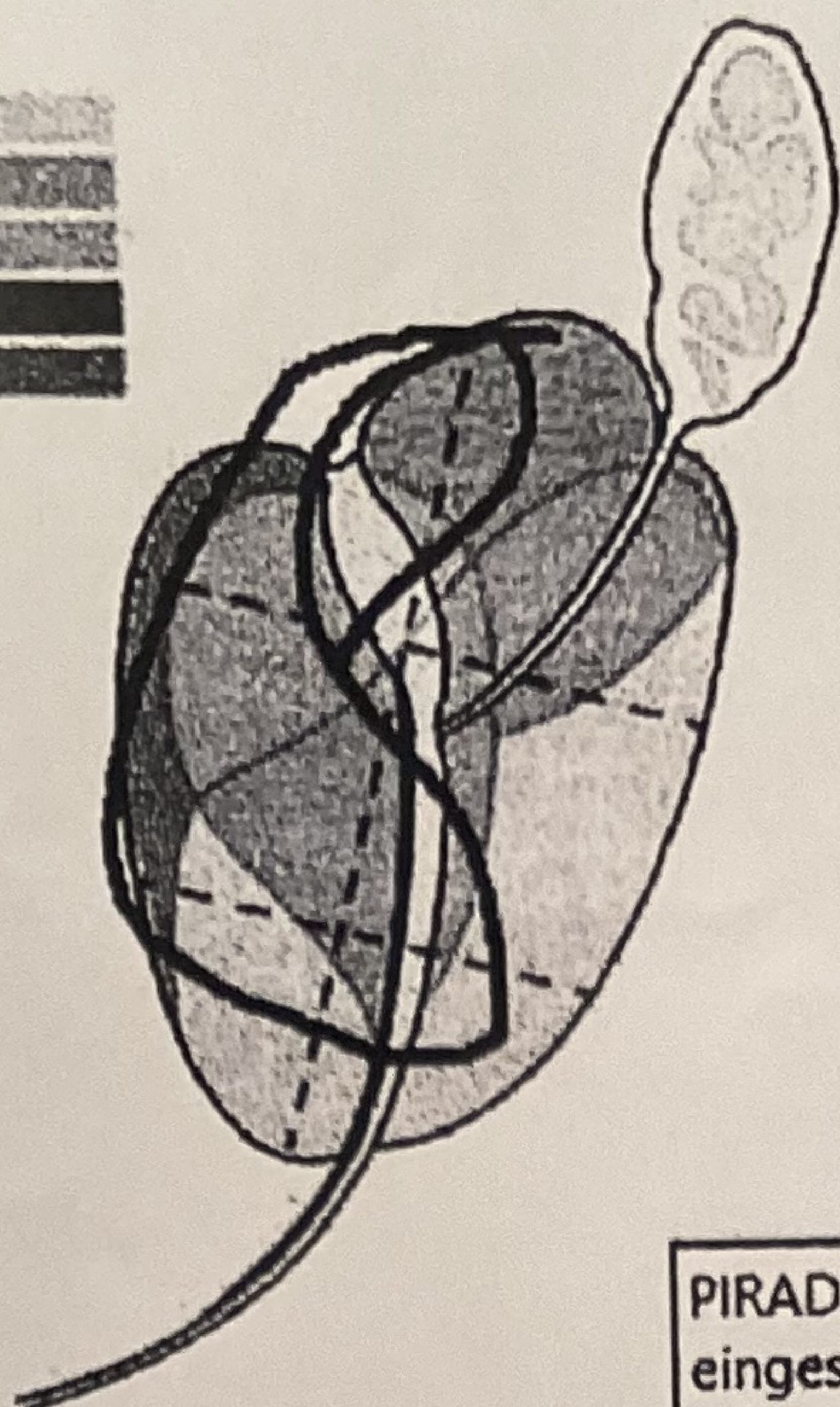

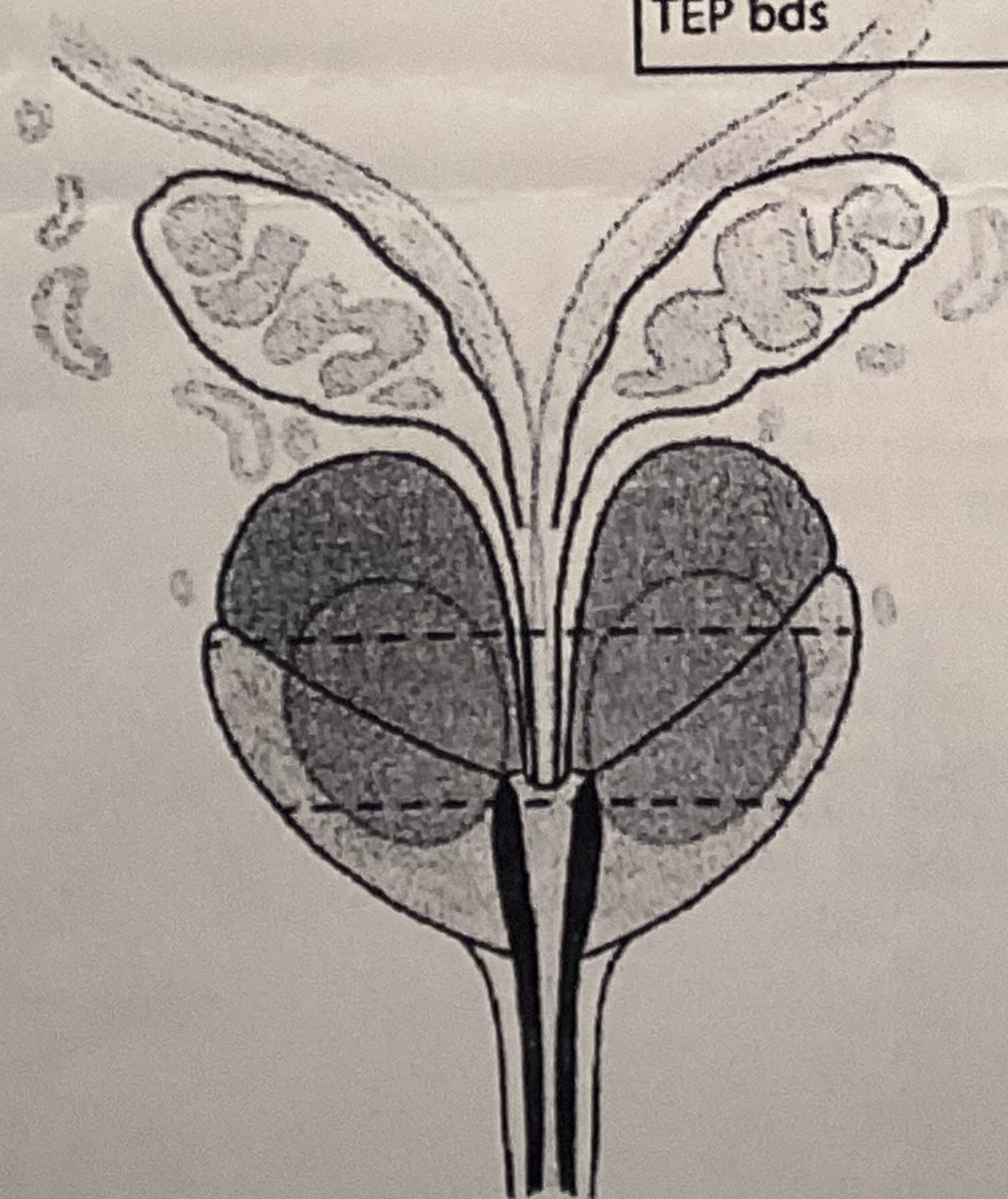

PIRADS 5,
eingeschränkte
Beurteilbarkeit bei
TEP bds



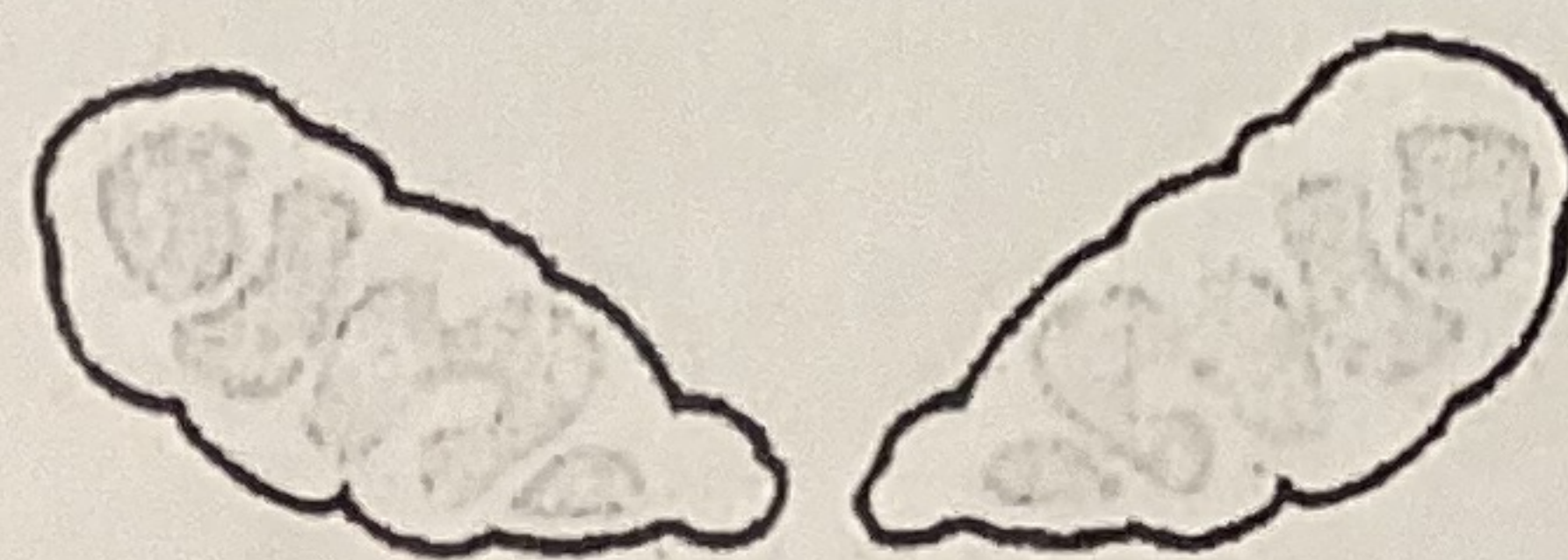

Seminal Vesicles

R

L



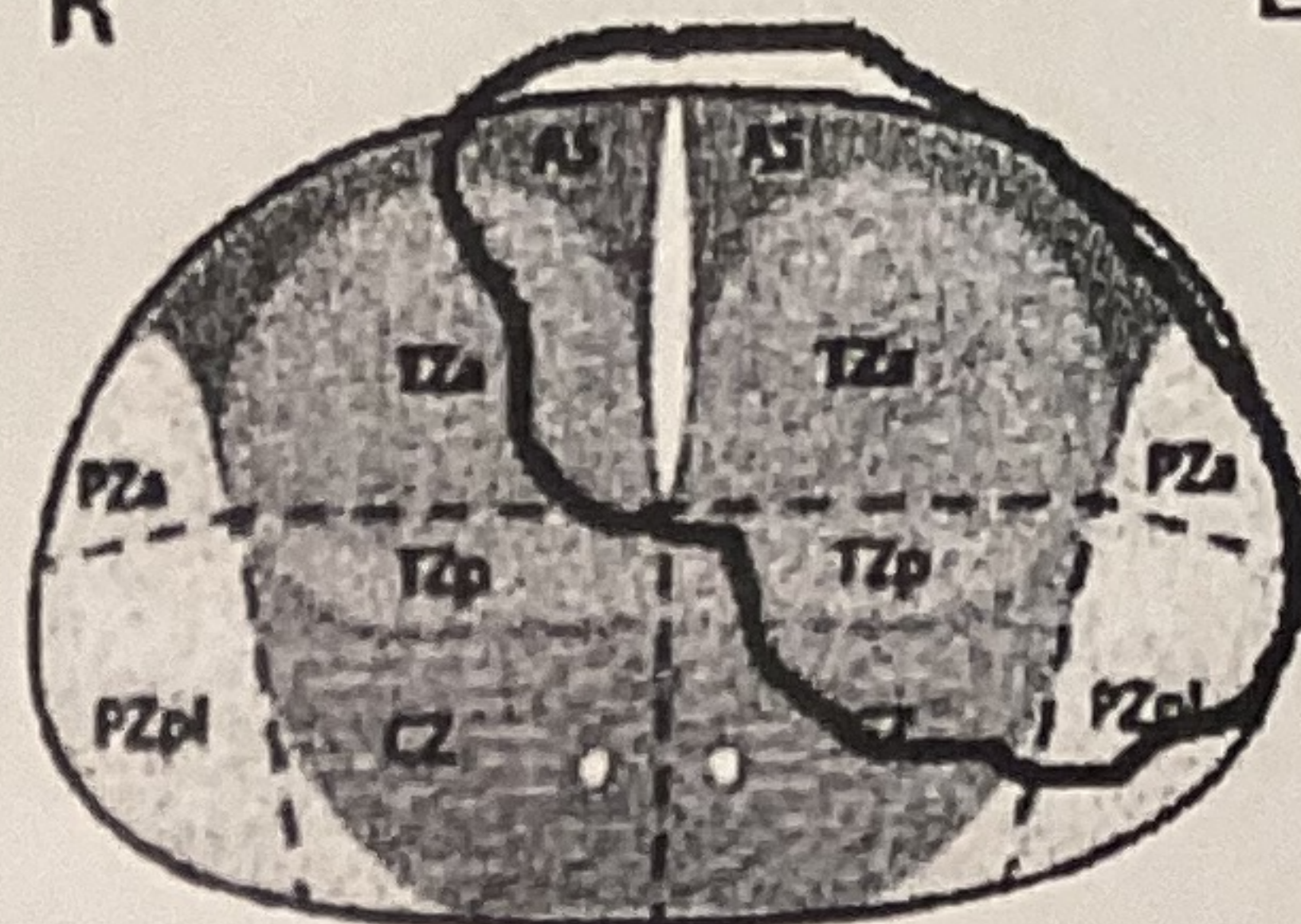

Base



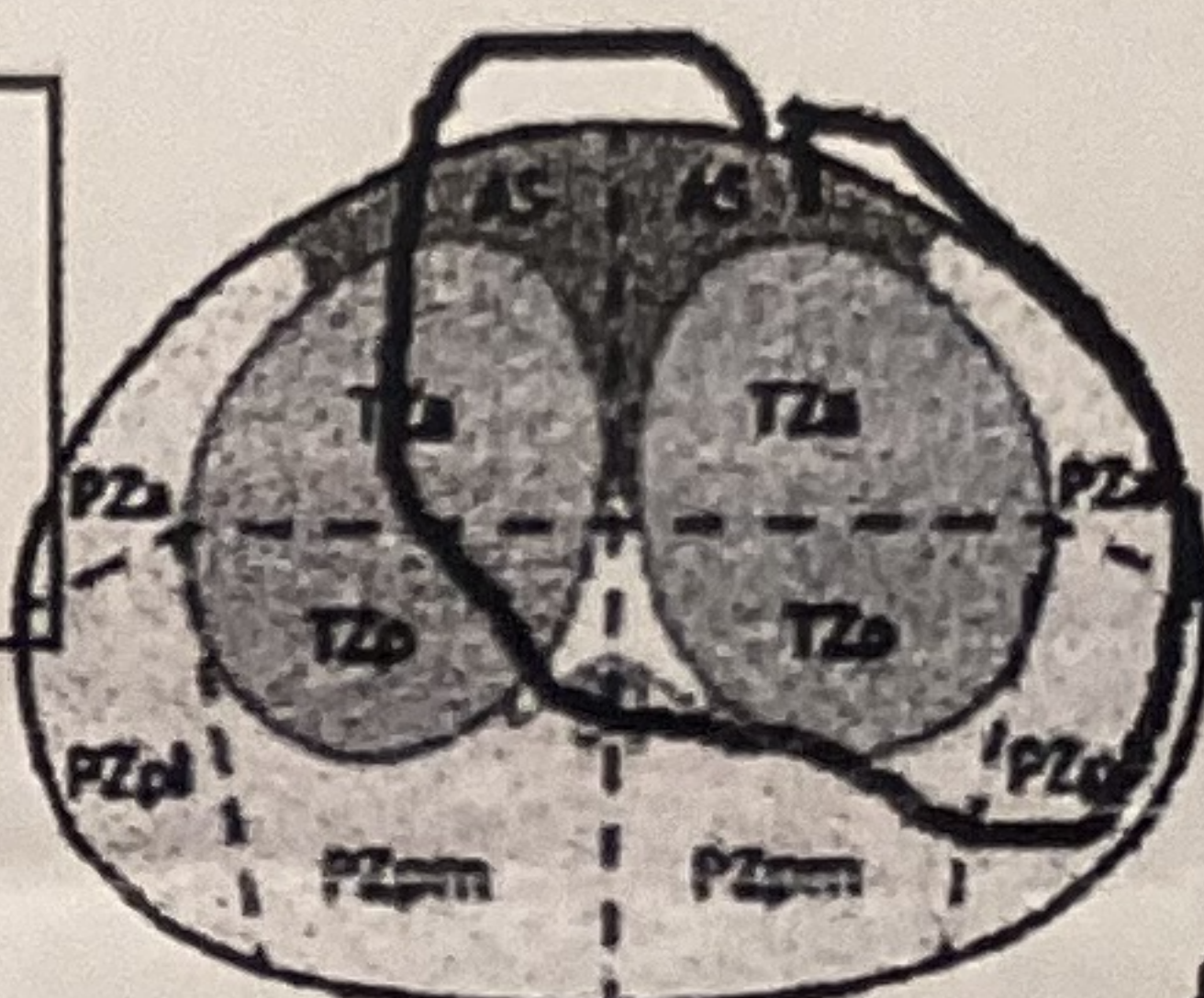

Mid



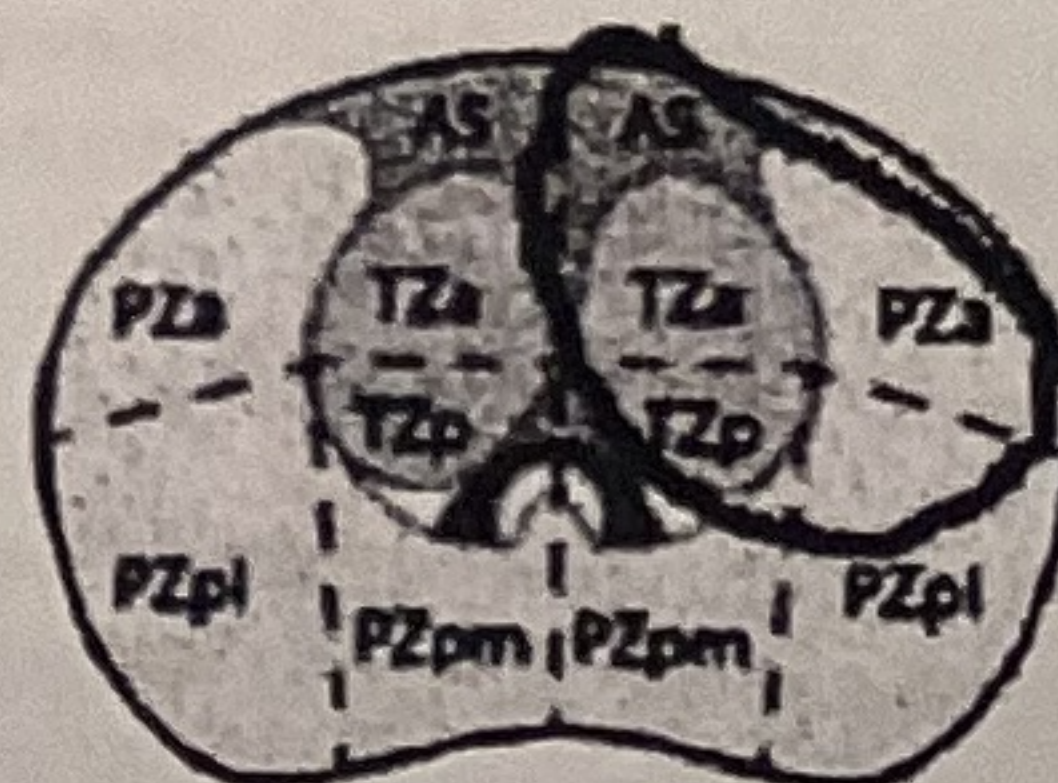

Apex



Urethra